

Typical facial appearance of chronic GVHD

H Gozde Gul , M Ali Erkurt, Irfan Kuku and Emin Kaya*

Inonu University , Turgut Ozal Medicine Center , Stem cell transplantation Unit, Turkey

Image article



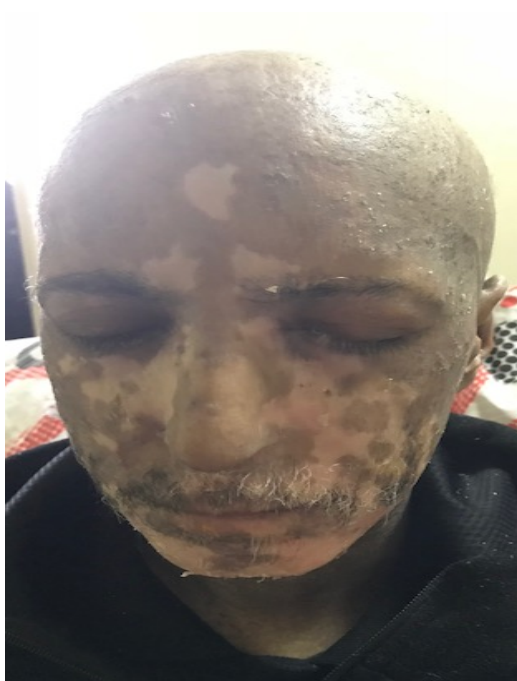

Figure 1. He has been diagnosed with AML and he has done allogenic stem cell transplantation for two years. He came up to clinic with hypopigmented and maculopapüler facial excoriated lesions. He had photopheresis and ruxolitinib treatment with the chronic GVHD diagnosis.

Copyright: ©2018 Gul KG. This is an open-access article distributed under the terms of the Creative Commons Attribution License, which permits unrestricted use, distribution, and reproduction in any medium, provided the original author and source are credited.

***Correspondence to:** Emin KAYA, Inonu University , Turgut Ozal Medicine Center , Stem cell transplantation Unit, Turkey, Tel: 0422 341066 / 4203; Fax: 0422 3410728; E-mail: erkurtali@hotmail.com

Received: May 21, 2018; **Accepted:** May 28, 2018; **Published:** May 30, 2018