

Emphysematous pyelonephritis

Snehal Sonawane* and Shoujin Wu

Department of Pathology, University of Illinois at Chicago, 840 S. Wood st, Suite 130 CSN, Chicago, IL, 60612, USA

Introduction

Emphysematous pyelonephritis (EPN) is a rare, severe, special form of pyelonephritis with radiologic significance affecting female diabetes. It is characterized by severe, necrotizing, infection of the renal parenchyma, collecting ducts, and perinephric tissues by gas forming microorganisms (e.g. *Escherichia coli*, *Klebsiella*). Diverse pathologic features in EPN can cause diagnostic dilemma for pathologist.

Case

We report a case of 75 year diabetic, hypertensive male with history of lacunar Infarcts and benign prostatic hyperplasia presented with generalized weakness. Laboratory examination revealed neutrophilic leukocytosis, hyperglycemia with *Escherichia coli* in urine and blood culture. Patient received culture directed antibiotics. Despite subsequent surveillance blood cultures were negative; his clinical condition deteriorated. CT scan of the abdomen showed air in the collecting system of the left kidney with no discrete abscess, consistent with EPN. Patient failed to improve and underwent radical nephrectomy.

Macroscopic examination of the kidney showed patchy areas of soft, tan/red areas of discoloration (0.7-2.6 cm) with partial loss of corticomedullary junction and no obvious mass lesions. Histology showed neutrophilic abscesses, necrosis of renal parenchyma and emphysematous cystic spaces with no definite lining. Thrombosis, focal glomerulosclerosis and acute tubular necrosis was noted in adjacent kidney parenchyma. The differential consideration's mainly included analgesic nephropathy complicated by bacterial infection, xanthogranulomatous pyelonephritis, neutrophilic infiltrate associated with myeloma cast nephropathy, acute lobar nephronia, developmental hypoplasia (Ask Upmark kidney), and ischemia/infarction. The diagnosis of EPN was rendered considering the radiological and histopathological findings.

Discussion

Age and sex

Emphysematous pyelonephritis (EPN) is preponderant in females (female-male ratio, 5.9:1), due to their high susceptibility to the urinary tract infections. The mean age of occurrence was 60 years (age range 37 to 83 years) in a largest published retrospective study [2]. Another literature review of 135 patients with emphysematous cystitis showed similar findings female preponderance (64%) and mean age was 66 years [3]. Left kidney is affected more commonly than the right kidney due to preponderance of the right sided urinary tract infections [2].

Symptoms

EPN presents with symptoms of acute pyelonephritis which mainly includes fever with chills and rigors, dysuria, flank pain associated with

nausea and vomiting. The clinical signs show flank tenderness, crepitus around the kidney area and rapid progression to septic shock may occur [2,4].

Laboratory findings

The hematologic evaluation shows leukocytosis in 70-80% of the cases with thrombocytopenia in 15-20% of the cases in a reported series of cases [5,6]. Urine examination reveals hematuria, proteinuria and changes suggestive of acute renal failure. The biochemical findings show acid base disturbance and changes of acute kidney failure [2]. Patients having diabetes may show high levels of blood glucose.

The most common organisms cultured from urine and pus include lactate-fermenting organisms capable of producing gas include *E. coli*, *Klebsiella pneumoniae*, *Proteus*, *Candida*, *Clostridium*, other organisms include anaerobic *Streptococci* and *Pseudomonas*.

Imaging features

Imaging shows gas accumulated within the renal collecting system and perinephric tissue. In some cases, gas may found extending into the scrotal sac and spermatic cord. The differential considerations of gas around the perinephric tissue include emphysematous pyelitis, iatrogenic intervention of urinary bladder or pyelonephric system and fistulas communication with bowel.

A plain radiograph can be used a screening tool for EPN and shows an abnormal gas shadow in the renal bed. Ultrasound of abdomen shows enlarged kidney with hypo echoic shadows within the renal calices and renal sinus and can give additional information about the urinary tract obstruction. CT scan is definitive modality for diagnosis of EPN preoperatively as it gives better information regarding extent of the renal and peri-renal involvement by the disease [9]. There are different classification schemes developed for EPN based on involvement of kidney parenchyma and perinephric tissue. The first classification was three tier system proposed by Michaeli *et al.* [7] based on the plain abdominal film of kidney, ureter and bladder and intravenous pyelogram and had below mentioned categories. I. Gas in renal parenchyma or perinephric tissue, II. Gas in kidney and its surroundings, III. Extension of gas through fascia or bilateral disease. Wan *et al.* [8] later categorized EPN in two tier system based on CT scan findings as I. Renal necrosis with presence of gas but no fluid, II. Parenchymal gas associated with fluid in renal parenchyma, perinephric space or collecting system. Most recent classification by

Correspondence to: Snehal Sonawane, Department of Pathology, University of Illinois at Chicago, 840 S. Wood st, Suite 130 CSN, Chicago, IL, 60612, E-mail: snehal@uic.edu

Received: January 03, 2017; **Accepted:** March 01, 2017; **Published:** March 04, 2017

Tseng H *et al.* [2] also graded this entity in four tier system based on CT scan findings as I. Gas in collecting system only. II. Parenchymal gas only, 3A. Extension of gas in perinephric space, 3B. Extension of gas in pararenal space, IV. EPN in solitary kidney or bilateral disease.

Etiology

Gas forming bacteria are main causative factor for EPN. In diabetic patients uncontrolled blood glucose levels.

Gross examination findings

Macroscopic examination shows kidney with cortical patchy, soft areas of tan red discoloration/infarcts, papillary necrosis with partial or complete loss of corticomedullary junction. Multiple abscess can be seen and dilated cyst like spaces formed due to gas accumulation may or may not be identified grossly.

Microscopic examination findings

Histology shows neutrophilic abscesses, necrosis of renal parenchyma (Figures 1 and 2) and emphysematous cystic spaces formed by gas bubbles with no definite lining. Patchy areas of coagulative necrosis and bacterial colonies also can be noted [10]. These changes focally or diffusely involve kidney parenchyma and perirenal soft tissue involvement also can be seen depending on extent of the disease process. Thrombosis, glomerulosclerosis and acute tubular necrosis can be seen in adjacent kidney parenchyma. The differential consideration's mainly include analgesic nephropathy complicated by bacterial infection, xanthogranulomatous pyelonephritis, neutrophilic infiltrate associated

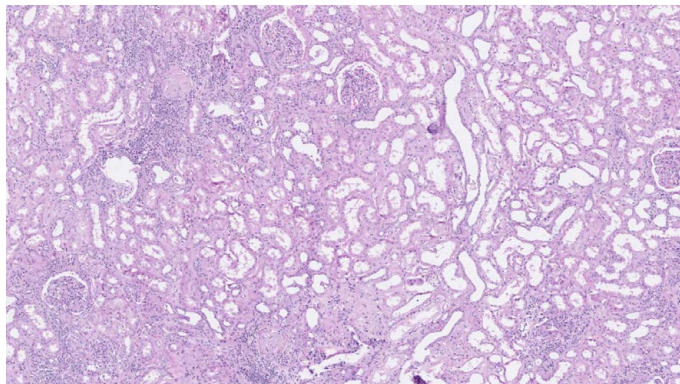

Figure 1. Low magnification view of emphysematous pyelonephritis: Image shows neutrophilic abscesses and glomerulosclerosis in adjacent kidney parenchyma.

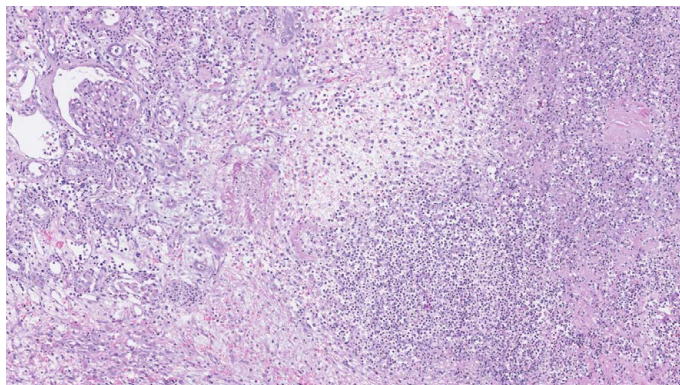

Figure 2. Low magnification view of emphysematous pyelonephritis: Image shows neutrophilic abscesses and glomerulosclerosis in adjacent kidney parenchyma.

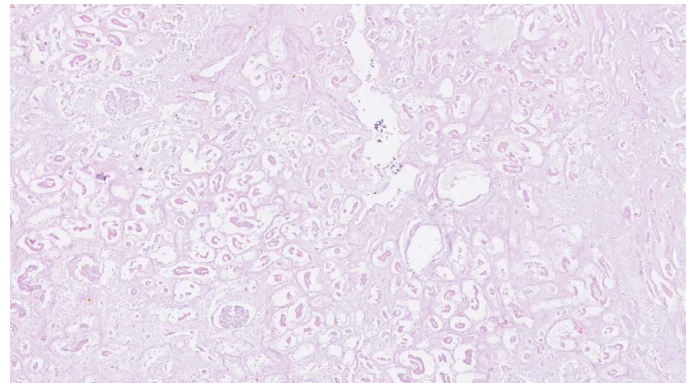

Figure 3. Low magnification view of emphysematous pyelonephritis: Image shows emphysematous cystic spaces with no definite lining, acute tubular necrosis in adjacent kidney parenchyma.

with myeloma cast nephropathy, acute lobar nephronia, and ischemia/infarction [10].

Treatment and prognosis

EPN is associated with significant mortality rate which may go up to 25%. The most appropriate management of EPN is still controversial and there are conflicting reports regarding conservative management versus nephrectomy.

Conclusion

EPN is a rare, potentially life threatening condition. Clinical information in correlation with imaging and pathologic findings is crucial to clinch the diagnosis.

References

1. Pontin AR, Barnes RD (2009) Current management of emphysematous pyelonephritis. *Nat Rev Urol* 6: 272-9. [[Crossref](#)]
2. Huang JJ, Tseng CC (2000) Emphysematous Pyelonephritis Clinoradiological Classification, Management, Prognosis, and Pathogenesis. *Arch Intern Med* 160: 797-805. [[Crossref](#)]
3. Thomas AA, Lane BR, Thomas AZ, Remer EM, Campbell SC (2007) Emphysematous cystitis: a review of 135 cases. *BJU Int* 100:17. [[Crossref](#)]
4. Khaira A, Gupta A, Rana DS, Gupta A, Bhalla A, et al. (2009) Retrospective analysis of clinical profile, prognostic factors and outcomes of 19 patients of emphysematous pyelonephritis. *Int Urol Nephrol* 41: 959-66. [[Crossref](#)]
5. Tang HJ, Li CM, Yen MY, Chen YS, Wann SR, et al. (2001) Clinical characteristics of emphysematous pyelonephritis. *J Microbiol Immunol Infect* 34: 125-30. [[Crossref](#)]
6. Narlawar RS, Raut AA, Nagar A, Hira P, Hanchate V, et al. (2004) Imaging features and guided drainage in emphysematous pyelonephritis: a study of 11 cases. *Clin Radiol* 59: 192-7. [[Crossref](#)]
7. Michaeli J, Mogle S, Perlberg S, Heiman S, Caine M (1984) Emphysematous pyelonephritis. *J Urol* 131: 203-7.
8. Wan YL, Lee TY, Bullard MJ, Tsai CC (1996) Acute gas-producing bacterial renal infection: correlation between imaging findings and clinical outcome. *Radiology* 198: 433-8.
9. Nayeemuddin M, Wiseman OJ, Turner AG (2005) Emphysematous pyelonephritis. *Nature Clinical Practice Urology* 2: 108-112.
10. David G. Bostwick, Liang Cheng, Urologic Surgical Pathology.

Copyright: ©2017 Sonawane S. This is an open-access article distributed under the terms of the Creative Commons Attribution License, which permits unrestricted use, distribution, and reproduction in any medium, provided the original author and source are credited.