

Case Report

Inflammatory myofibroblastic tumor of proximal urethra in a pregnant female: a unique case report

Ajay Kumar G^{1*}, M C Venkateswarlu², M N Reddy³, B Prasad Babu⁴, Kalyan Koti⁵ and Anil Kumar⁶

¹Department of Urology, Sentini Hospitals, Vijayawada, Andhra Pradesh, India

²Department of General Surgery, Siddhartha Medical College, Vijayawada, Andhra Pradesh, India

³Department of Urology, Kamineni Hospitals, Hyderabad, India

⁴Department of Radiology, Sentini Hospitals, Vijayawada, Andhra Pradesh, India

⁵Department of Pathology, Sentini Hospitals, Vijayawada, Andhra Pradesh, India

⁶Department of Anaesthesiology, Sentini Hospitals, Vijayawada, Andhra Pradesh, India

Abstract

Inflammatory Myofibroblastic Tumour (IMT) is a rare spindle tumour that mimics malignant processes. It can affect any part of the body, but rarely occurs in the genitourinary tract. We report a case of urethral IMT in a 31-year-old pregnant female of 18 weeks gestational age. The diagnosis was established by histopathological findings. This is the first document case in the world, as no such documentation has been made in a pregnant female.

Introduction

Inflammatory Myofibroblastic Tumour (IMT) is a rare entity of vague etiology and pathogenesis [1]. It appears to be a benign process mimicking malignant processes. IMT can affect any part of the body, but is common in the lung and orbit [2]. It rarely occurs in the genitourinary tract, in which the bladder is its most common site [3]. We report a case of urethral IMT in a 31-year-old pregnant female of 18 weeks gestational age.

Case history

A 31-year-old pregnant woman of 18 weeks gestational age presented to our hospital. Her complaints of increased frequency of urination, obstructive urinary symptoms of 10 days duration. She has 1 male child. Her medical history was clear and she was not a smoker. Physical examination of the external genitalia was done in the lithotomy position, which does not reveal a mass at the external urethral meatus. Ultrasonography of the KUB region performed which revealed a polypoidal mass of size 3.8*2.5 cm originating near to the bladder neck. Confirmation done by MRI of pelvis. The mass was planned to be excised after explaining associated risks regarding outcomes of pregnancy. Thereafter, cystoscopy was performed which showed a mass originating from the proximal urethra and projecting into bladder. Near total resection of the tumour was done and the mass was subjected to histopathology. Histopathological findings showed fascicles of spindle cells proliferation consisting of fibroblastic and myofibroblastic cells accompanied by a prominent infiltration of lymphocytes and plasma cells. Post operatively there were no maternal and fetal complications. The patient's symptoms improved and the fetus is doing well at 7 weeks follow-up.

Discussion

Inflammatory Myofibroblastic Tumour is a rare spindle tumour

which mimics malignant lesions [4]. Because of its histological heterogeneity, it has received many names over the past years, including plasma cell pseudotumor, inflammatory pseudotumor, xanthomatous pseudotumor, pseudosarcomatous myofibroblastic proliferation, inflammatory myofibrohistiocytic proliferation, atypical fibromyxoid tumor and atypical myofibroblastic tumour [3-5]. It is not clear whether IMT is benign, malignant or part of a spectrum of benign to malignant spindle soft tissue tumours. The World Health Organization continues to classify myofibroblastic tumour as a distinct borderline lesion with uncertainty as to whether it is reactive or neoplastic in nature.

Since IMT was first reported by Symmers on 1921, IMT has been found at various organs [6]. Although the lung was the best known and most common site, it has subsequently been recognized involving a wide variety of anatomic sites. In the genitourinary tract IMT has been reported in the kidney, urethra, prostate, ureter and rete testis but is most frequently observed in the bladder. While pulmonary IMT occurs more commonly in mid-adulthood, extrapulmonary IMT occurs more often in the soft tissues and viscera for children and young adults [7].

Radiologic findings of inflammatory pseudotumor in the genitourinary tract (e.g., kidney and bladder) are nonspecific. Ultrasound imaging and contrast-enhanced computed tomography findings show variable patterns, whereas magnetic resonance imaging

Correspondence to: Ajay Kumar G, Department of Urology, Sentini Hospitals, Vijayawada, Andhra Pradesh, India, Tel: +919666940001; **E-mail:** drjay707@gmail.com

Key words: myofibroblasts, tumor, urethra

Received: December 02, 2015; **Accepted:** December 24, 2015; **Published:** December 28, 2015

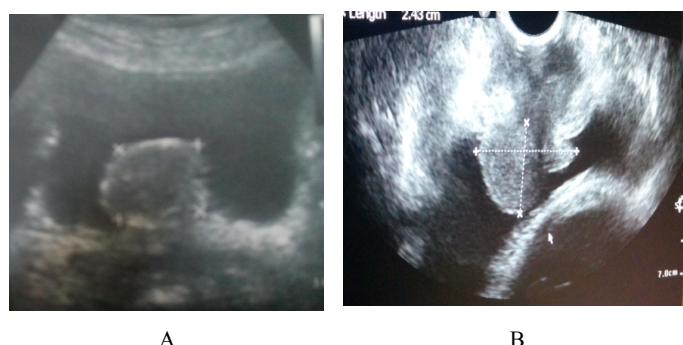

Figure 1. A) Trans-Abdominal USG showing a polypoid mass of size 3.8*2.5 cms in the bladder. **B)** Trans-Vaginal USG showing similar findings.

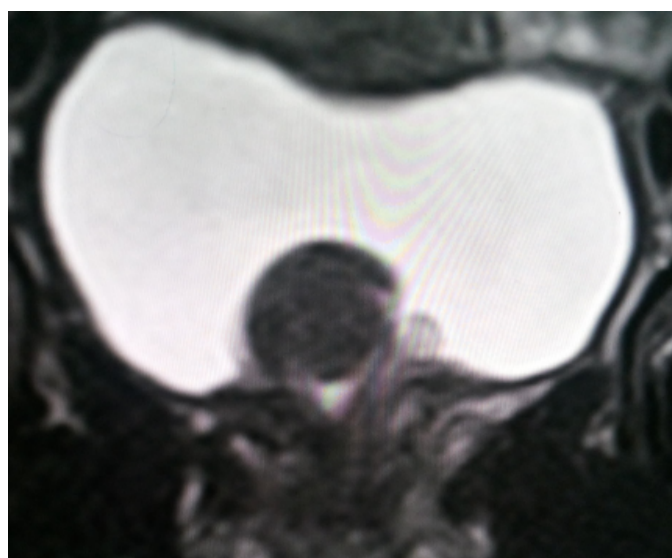

Figure 2. MR Pelvis showing 3.8*2.5 cms tumor originating from the neck of bladder.

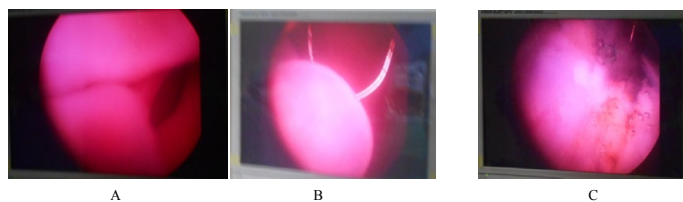

Figure 3. A) Intra-operative cystoscopy images showing tumor arising from the proximal urethra and extending into bladder. **B)** Resection of the tumor. **C)** Post resection image in the proximal urethra.

shows a hypointense lesion on T1- and T2-weighted images (possibly reflecting the fibrotic change) and shows marked gadolinium enhancement. These variable radiologic findings may be attributed to the various degrees of fibrosis, cellular infiltration, and dynamic change

Occurring during the inflammatory process. So although definite radiologic differentiation from malignancy is not clearly possible, manifestations of inflammatory pseudotumor and also imaging-guided biopsy can help avoid unnecessary radical surgery [8]. However, due to the specific location of urethral IMT, it seems that radiology cannot be very helpful in its diagnosis.

Patients may present with fever, weight loss, growth retardation, thrombocytosis, iron deficiency anemia, hypergammaglobulinemia,

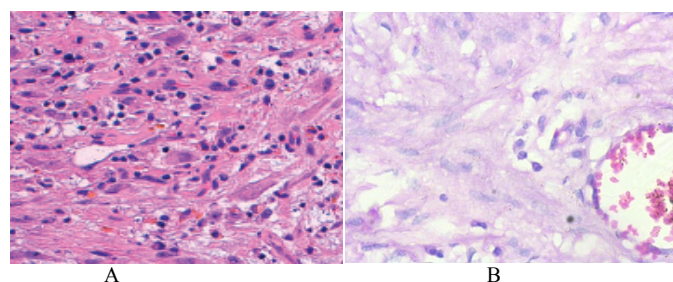

Figure 4. A) Inflammatory cells like plasma cells, lymphocytes and granulocytes. (H&E staining x20). **B)** Photomicrograph showing sheets of spindle cells and plasma cell infiltrate indicated by arrow (H&E x400).

symptoms related to mass effect, or a combination of these signs and symptoms [2]. The differential diagnosis of IMT includes both benign and malignant lesions. Leiomyoma is a benign lesion which stains positively for vimentin, smooth muscle actin and desmin, similar to IMT. Also leiomyosarcoma, sarcomatoid carcinoma and rhabdomyosarcoma are malignant lesions which can be categorized in the differential diagnosis of IMT.

The microscopic features of the IMT are a myxoid, spindle cell dominant and less compact appearance [8]. In all of the lesions, the mixed inflammatory infiltration was a distinctive microscopic feature. The spindle cells were reactive with antibodies to vimentin, smooth muscle actin, and muscle-specific action in a majority of cases [7]. Three basic histological patterns are recognized, which are myxoid/vascular, compact spindle cells, and hypocellular fibrous patterns [9]. The three patterns might be equally represented with one blending into another, or one or two patterns might predominate. And none of which had any discernible relationship to prognosis. Typical IMTs can be locally aggressive, sometimes requiring radical surgical resection. Metastasis is not seen in typical cases with only a rare incidence of malignant transformation and remote metastasis [5].

While reviewing the literature, only 3 cases of IMT of the urethra in a female patient have been documented. No documentation of IMT in a pregnant female urethra has been made yet.

Conclusion

Although rare, IMT should be considered in the differential diagnosis of urethral masses in female patients. Also, both the surgeon and patient should be aware of its probable risk of malignant transformation and recurrence; therefore follow-up is warranted.

References

- Li Z, Wang W, Wang Y, Zhai X, Tian Y, et al. (2013) Inflammatory myofibroblastic tumor of the kidney with viral hepatitis B and trauma: A case report. *Oncol Lett* 6: 1741-1743. [\[Crossref\]](#)
- Patnana M, Sevrukov AB, Elsayes KM, Viswanathan C, Lubner M, et al. (2012) Inflammatory pseudotumor: the great mimicker. *AJR Am J Roentgenol* 198: W217-W227. [\[Crossref\]](#)
- Zhang HH, Qi F, Zu XB, Xu L, Liu LF, et al. (2012) Recurrence of inflammatory myofibroblastic tumor in bladder secondary to prostate treated with laparoscopic radical cystectomy. *Med Sci Monit* 18: CS63-CS66. [\[Crossref\]](#)
- Cheng L, Foster SR, MacLennan GT, Lopez-Beltran A, Zhang S, et al. (2008) Inflammatory myofibroblastic tumors of the genitourinary tract--single entity or continuum? *J Urol* 180: 1235-1240. [\[Crossref\]](#)
- Montgomery EA, Shuster DD, Burkart AL, Esteban JM, Sgrignoli A, et al. (2006) Inflammatory myofibroblastic tumors of the urinary tract: a clinicopathologic study of 46 cases, including a malignant example inflammatory fibrosarcoma and a subset

- associated with high-grade urothelial carcinoma. *Am J Surg Pathol* 30: 1502-1512. [[Crossref](#)]
6. Lim SJ, Kim GY, Park JH, Kim YW, Park YK, et al. (1999) Inflammatory Myofibroblastic Tumor of the Mesentery. *Korean J Pathol* 33: 729-732. [[Crossref](#)]
7. Coffin CM, Watterson J, Priest JR, Dehner LP (1995) Extrapulmonary inflammatory myofibroblastic tumor (inflammatory pseudotumor). A clinicopathologic and immunohistochemical study of 84 cases. *Am J Surg Pathol* 19: 859-872. [[Crossref](#)]
8. Park SB, Cho KS, Kim JK, Lee JH, Jeong AK, et al. (2008) Inflammatory pseudotumor (myoblastic tumor) of the genitourinary tract. *AJR Am J Roentgenol* 191: 1255-1262. [[Crossref](#)]
9. Coffin CM, Humphrey PA, Dehner LP (1998) Extrapulmonary inflammatory myofibroblastic tumor: a clinical and pathological survey. *Semin Diagn Pathol* 15: 85-101. [[Crossref](#)]