# **Review Article**



ISSN: 2397-9631

# Persistent pineoblastoma: Complete response and >26 years overall survival in a ten-month-old female treated with antineoplastons

Stanislaw R. Burzynski<sup>1\*</sup>, Gregory S. Burzynski<sup>1</sup>, Tomasz J. Janicki<sup>1</sup>, and Samuel W. Beenken<sup>2</sup>

<sup>1</sup>Medical Division, Burzynski Clinic., Houston, Texas, USA <sup>2</sup>Oncology Writings, Calera, Alabama, USA

#### Abstract

Pineoblastomas account for 24-50% of pediatric pineal parenchymal tumors. They are aggressive, being classified as grade 4 tumors by the World Health Organization (WHO). Objectives: A young female child with persistent pineoblastoma after maximal surgery is presented to 1) demonstrate efficacy of ANP therapy (Antineoplaston A10 {Atengenal} and Antineoplaston AS2-1 {Astugenal}) in treatment of pineoblastoma and 2) review Protocol BT-12, a "Phase II Study of Antineoplastons A10 and AS2-1 in Children with Primitive Neuroectodermal Tumors," which utilized intravenous (IV) ANP therapy. Extensive prior experience with ANP therapy in clinical studies led to its delivery every four hours via subclavian catheter and infusion pump. Tumor response was measured by magnetic resonance imaging (MRI) utilizing gadolinium enhancement and by positron emission tomography (PET). Findings: At ten months of age, this child underwent biopsy of a pineal tumor, which provided the diagnosis of pineoblastoma, ventricular shunting, and sub-total tumor resection, performed elsewhere. Her parents refused a pilot chemotherapy study and, at one year of age, this child presented to the Burzynski Clinic (BC) with persistent disease. Baseline MRI at the BC revealed a measurable enhancing nodule (2.7 cm x 2.2 cm) in the pineal region. IV ANP therapy began in February 1997 and ended in March 2003 when a complete response (CR) was achieved based on PET scan criteria. Subsequently, the child received eight months of oral Antineoplastons as maintenance therapy. At last follow-up, >26 years and two months from diagnosis and >26 years since the start of IV ANP therapy, the patient was healthy, showing no evidence of tumor recurrence. Conclusions: The utilization of ANP therapy to produce a long-lasting CR in a child with persistent pinealoma is presented. We conclude that ANP therapy is an attractive therapeutic option for children with pineoblastoma. Continued study in clinical studies is indicated.

# Introduction

Pineoblastomas are primitive neuroectodermal tumors (PNET) located in the pineal region and on histology and imaging closely resemble medulloblastomas and retinoblastomas [1]. Originating from pinealocytes and/or their precursors, they account for 24-50% of pineal parenchymal tumors and typically occur in infants and young children [2,3]. They are the most aggressive pineal parenchymal tumor, being classified as grade 4 tumors by the World Health Organization (WHO) [4]. Magnetic resonance imaging (MRI) frequently shows a >3 cm diameter enhancing tumor with heterogeneous signal intensities and necrotic and hemorrhagic regions [5].

Close to 5% of patients with hereditary retinoblastoma develop midline suprasellar/pineal neuroblastic tumors (trilateral retinoblastoma) [2,6]. Patients with mutation of the DICER1 tumor suppressor gene, have an increased risk for developing pineoblastomas [7].

Approximately 15% of pineoblastomas present with cerebrospinal fluid (CSF) seeding at presentation while also tending to directly involve adjacent brain structures [1]. Due to compression of the cerebral aqueduct, pineoblastomas are almost always associated with obstructive hydrocephalus. Compression of the tectal plate can result in the Parinaud syndrome (upward gaze palsy, absent pupillary response to light, nystagmus) [8]. Other symptoms include headache, ataxia, abnormal behavior, cognitive impairment, and memory loss.

Treatment consists of surgery, radiation therapy (RT) in children >3 years of age, and chemotherapy. In cases of persistent or recurrent

disease, stereotactic radiosurgery is frequently utilized [9]. Surgery is performed to relieve hydrocephalus, make a definitive diagnosis, and to remove as much of the tumor as possible without further impairment of the patient's neurologic status. RT is utilized to treat the primary tumor bed as well as the brain and spinal cord because of the possibility of CSF seeding [10]. Stereotactic radiosurgery minimizes the dose delivered to critical adjacent structures and had been proposed as an alternative method of radiation delivery [11]. Chemotherapy (neoadjuvant, chemoradiation, adjuvant) is also utilized in attempt to control tumor growth. The role of chemotherapy remains to be defined. Prospective evaluation is needed [12]. With no standardized therapy for this rare tumor, patients are often treated in clinical trials [9]. We present here the successful use of ANP therapy (Antineoplaston A10 {Atengenal} and Antineoplaston AS2-1 {Astugenal}) in the treatment of a child with a persistent pineoblastoma after maximal surgery.

### Materials and methods

At ten months of age, the child presented elsewhere with an inability to gaze upward. She was noted to have increased head circumference

\**Correspondence to:* Stanislaw R. Burzynski, Medical Division, Burzynski Clinic., Houston, Texas, USA, Tel: 713-335-5697; F: 713-335-5658; E-mail: srb@ Burzynskiclinic.com

Key words: antineoplastons, brain tumor, pediatric pineoblastoma, persistent pineoblastoma, phase II studies

Received: June 08, 2023; Accepted: June 15, 2023; Published: June 22, 2023

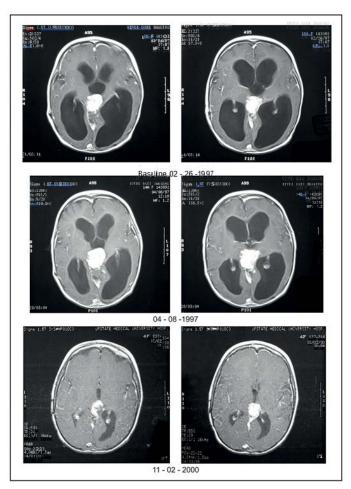

Figure 1. Axial MRI images during before and during ANP therapy [29]: February 26, 1997 - Baseline brain MRI showing persistent/progressive pineoblastoma following subtotal resection; April 8, 1997 – Six-week follow-up brain MRI showing a 40.1% increase in the size of the persistent/progressive pineoblastoma; November 2, 2000 – Three-year and 8-month follow-up brain MRI showing a 36.0% decrease in the size of the persistent/recurrent pineoblastoma.

ANP therapy = Antineoplaston A10 (Atengenal) and Antineoplaston AS2-1 (Astugenal); MRI = magnetic resonance imaging.

and bulging of the anterior fontanelle. She was lethargic and irritable, was unable to feed adequately, showed impaired coordination, and had not met her developmental milestones. MRI of the brain on December 18, 1996, showed obstructive triventicular hydrocephalus secondary to a heterogenous, cystic pineal mass, which measured approximately 3.0 cm in maximum diameter and enhanced with gadolinium. Biopsy of the mass was performed, and examination of the microscopic slides confirmed a diagnosis of pineoblastoma. On December 20, 1996, a ventricular shunt was successfully placed, and subtotal resection of the tumor was performed. A computerized tomography (CT) scan of the brain, on December 28, 1996, confirmed that the shunt was in place and there was significant decrease in the child's hydrocephalus (right ventricle > left ventricle). On January 7, 1997, brain MRI showed a measurable and enhancing mass in the pineal region consistent with persistent pineoblastoma. Her parents refused enrollment in a pilot chemotherapy study and at the age of one year, the child presented to the Burzynski Clinic (BC) with persistent disease. She had visual problems, discoordination, and had not met her developmental milestones. On February 26, 1997, baseline MRI at the BC revealed a measurable enhancing nodule (2.7 cm x 2.2 cm) in the pineal region (Figure 1).

The patient began intravenous (IV) ANP therapy according to Protocol BT-12, a "Phase II Study of Antineoplastons A10 and AS2-1 in Children with Primitive Neuroectodermal Tumors." In this single arm study, IV ANP therapy was delivered every four hours via a subclavian catheter and a programmable infusion pump.

The objectives of BT-12 were to 1) determine the efficacy of ANP therapy in children with primitive neuroectodermal tumors as determined by an objective response (OR) to therapy; 2) determine the safety and tolerance of ANP therapy in this group of patients; and 3) determine OR utilizing 1) MRI scans, which were performed every 8 weeks for the first two years, and then less frequently, and 2) PET scans as needed.

Eligibility criteria for BT-12 included 1) histologically confirmed primitive neuroectodermal tumor; 2) evidence of persistent/recurrent tumor as determined by gadolinium enhanced brain MRI performed within 2 weeks of study enrollment; 3) Tumor size  $\geq$  5mm; 4) Age of 6 months to 17 years; 5) Lansky Performance Status (LPS)  $\geq$  60%; and 6) Life expectancy  $\geq$  2 months. Gadolinium enhanced MRI of the brain was used in the diagnosis and follow-up of pineoblastoma. T2-weighted, T2-fluid attenuated inversion recovery (T2-FLAIR), T1 weighted, and T1-weighted contrast-enhanced images were obtained. Pineoblastomas are gadolinium-enhancing, therefore 1) sequential T1-weighted contrast-enhanced images and 2) PET scans were utilized to determine the effect of therapy [13].

As determined by MRI of the brain, the product of the two greatest perpendicular diameters of each measurable ( $\geq$  5mm) and enhancing lesion was calculated. Tumor size was defined as the sum of these products [14]. The response criteria were as follows: a complete response (CR) indicated complete disappearance of all enhancing tumor while a partial response (PR) indicated a 50% or greater reduction in total measurable and enhancing tumor size. CR and PR required a confirmatory brain MRI performed at least four weeks after the initial finding. Progressive disease (PD) indicated a 25% or greater increase in total measurable and enhancing tumor size, or new measurable and enhancing disease, while stable disease (SD) did not meet the criteria for PR or PD [14].

Protocol BT-12 was conducted in accordance with the U.S. Code of Federal Regulations, Title 21, Parts 11, 50, 56 and 312; the Declaration of Helsinki (1964) including all amendments and revisions; the Good Clinical Practices: Consolidated Guideline (E6), International Conference on Harmonization (ICH) and Guidance for Industry (FDA). By participating in this study protocol, the investigators agreed to provide access to all appropriate documents for monitoring, auditing, IRB review and review by any authorized regulatory agency. This Phase II study is described in Clinicaltrials.gov (CDR0000066492, NCT00003460).

# Results

Between April 1966 and January 2005, 13 children were accrued to BT-12 and treated at the BC. Twelve patients were evaluable while one was not evaluable due to technical problems with the follow-up MRIs. Median age was 6.1 years (range: 1.0 to 12.2 years). Ten children were male while 3 were female. Three children obtained a CR, 1 child achieved a PR, 1 child had SD, and 7 patients had PD. Table 1 details the tumor types and responses.

As previously discussed, the child presented here was evaluated at the BC following biopsy of a pineal tumor, which provided the diagnosis of pineoblastoma, and had subsequent placement of a ventricular shunt and a sub-total tumor resection, all performed

	Total Number	<b>Objective Responses</b>		Stable	Duo autorativo	Not
Type of Tumor		Complete Response*	Partial Response*	Stable Disease*	Progressive Disease*	Evaluable*
Medulloblastoma	8	1	-	1	6	-
Pineoblastoma	4	1	1	-	1	1
PNET	1	1	-	-	-	-
Totals	13	3	1	1	7	1

Table 1. Tumor	Types and Objective	Responses in Proto	ocol BT-12 [14].
----------------	---------------------	--------------------	------------------

\*Number

elsewhere. The child was then treated at the BC according to Protocol BT-12, a "Phase II Study of Antineoplastons A10 and AS2-1 in Children with Primitive Neuroectodermal Tumors", which utilized IV ANP therapy in the treatment of these tumors. The starting dose of A10 for this child was 0.91 g/kg/d. The dose was gradually increased to 20.04 g/kg/d and subsequently reduced to 5.05 g/kg/d. Her starting dose of AS2-1 was 0.24 g/kg/d. The dose was gradually increased to 0.65 g/kg/d and subsequently reduced to 0.22 g/kg/d. Upon completion of IV ANP therapy, the child received oral Antineoplastons as maintenance therapy, which was discontinued after eight months.

On April 8, 1997, six-week follow-up brain MRI showed a 40.1% increase in size of the pineoblastoma (Figure 1). On November 2, 2000, three-year and 8-month follow-up brain MRI showed a 36.0% decrease in the pineoblastoma (Figure 1). On February 24, 2003, following six years of IV ANP therapy, PET scan showed no residual hypermetabolic activity in the pineal region indicating a CR (Figure 2). At last follow-up, March 7, 2023, the patient was healthy, had received no other anti-tumor therapy, and showed no evidence of tumor recurrence (Figure 3). Overall survival (OS) has been >26 years.

All MRIs and PET scans of the brain showing an OR were reviewed by a prominent outside neuroradiologist. Consent was obtained from the patient for publication of the brain MRI images (Figure 1), the brain PET scan images (Figure 2), and the post-treatment photograph (Figure 3) presented in this report.

Adverse events (AEs) were graded according to the Common Terminology Criteria for Adverse Events Version 3.0 (CTCAE v.3). Ten patients accrued to BT-12 experienced a serious adverse event (SAE). Only two SAEs, a case of edema/fluid retention and a case of somnolence were thought to be due to ANP therapy. The children involved recovered fully. On the other hand, the child presented here experienced no SAEs thought to be due to ANP therapy.

### Discussion

Due to the rarity of pineoblastomas, there is little data on associated prognostic factors. Most research studies are small retrospective analyses and case studies, often with children and adults grouped together and/ or grouping together of a mixture of pineal region tumor types. Deng et al. [15], used the Surveillance, Epidemiology, and End Results (SEER) database to evaluate prognostic factors for pineoblastomas with the aim of individualizing tumor management

Data from all patients  $\leq$  17-years-old who were diagnosed with pineoblastoma between 1990 and 2013 was obtained from the SEER registry database. The Cox proportional hazards model was used for both univariate and multivariate analyses, for which survival status was the outcome variable [15]. The study was limited by the lack of detailed data on type and dose of RT and chemotherapy. In addition, all data was gathered retrospectively, resulting in some degree of selection bias. For the years 1990-213, the SEER database included 123 subjects with pediatric pineoblastoma, of which 59 were male (48%) and 64 were female (52%). The median age at diagnosis was 6 years. Seventy-five tumors remained localized (61%), 71 tumors were treated with sub-total resection (58%) and 81 tumors were treated with RT (66%). Deng et al. [15], utilizing multivariate analysis, found age > 5 years (P=0.004) and the use of RT (P=0.000) to be associated with improved survival. When compared to sub-total resection, unknown extent of surgery, or no surgery, i.e., biopsy only, gross total surgical resection (P=0.054) was also associated with improved survival. On the other hand, tumor size > 30 mm in maximum diameter (P=0.025) was associated with a worse outcome. The impact of tumor extension on survival was indeterminate [15].

Other investigators have demonstrated worse outcomes in younger patients [16-18] and the importance of the extent of surgical resection [9,19]. The advantages of RT have been reported in both adults and children [10,17,18]. Pineoblastomas are often treated with craniospinal/ whole brain RT, with a total dose of 36 Gray (Gy), followed by a boost to the primary tumor [20]. RT is avoided in children age  $\leq$  3 years of age because of its adverse effects on the developing brain [11]. For children with pineoblastoma, the role of chemotherapy remains to be defined. Prospective evaluation is needed [12].

In 2020, Liu et al. [21], utilizing methylation analysis, defined four clinically relevant pineoblastoma subgroups. Pineoblastoma subgroups differed in age at diagnosis, propensity for metastasis, cytogenetics, and clinical outcomes. The investigators demonstrated superior outcome in older children with average-risk pineoblastoma who received reduced-dose craniospinal irradiation (CSI) and suggested that the utilization

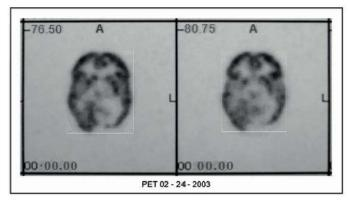

Figure 2. PET scan images after six years of ANP therapy [29]: February 24, 2003 – Pet scan shows no residual hypermetabolic activity in the pineal region indicating a CR. ANP therapy: Antineoplaston A10 (Atengenal) and Antineoplaston AS2-1 (Astugenal); PET: Positron emission tomography; CR: Complete response.



Figure 3. Post-treatment photographs of the patient. A) This photograph was taken in 2009 and shows good coordination and good range of motion of her extremities. B) This photograph was taken in 2021.

of molecularly defined treatment of pineoblastoma be considered as an option in the future [21].

We have presented the use of ANP therapy in a child diagnosed at age ten months with a very poor prognosis pineoblastoma (age < 5 years, sub-total surgical resection, and not eligible for RT). This child was treated for 6 years with IV ANP therapy and achieved a CR, which, at the time of her last follow-up, had persisted for > 26 years since the start of IV ANP therapy. Antineoplaston (ANP) research began in 1967, when significant deficiencies were noticed in the peptide content of the serum of patients with cancer compared with healthy persons. Initially ANP were isolated from the blood and later from urine [22].

Subsequent studies of the isolated ANP demonstrated that Antineoplaston A-10 and Antineoplaston AS2-1 were the most active ANPs. The chemical name of Antineoplaston A-10 is 3-phenylacetylamino-2,6-piperidinedione. It consists of the cyclic form of L-glutamine connected by a peptide bond to phenylacetyl residue. When given orally, Antineoplaston A10 resists the attack of gastric enzymes. In the small intestine, under alkaline conditions, 30% is digested into phenylacetylglutamine (PG) and phenylacetylisoglutaminate (isoPG) in a ratio of approximately 4:1. The mixture of synthetic PG and isoPG in a 4:1 ratio, dissolved in sterile water constitutes Antineoplaston A10 intravenous (IV) injection. Further metabolism of Antineoplaston A10 results in phenylacetate (PN). Both metabolites PG and PN have anticancer activity. The mixture of PN and PG in a 4:1 ratio, dissolved in sterile water constitutes Antineoplaston AS2-1 IV injection [23].

ANP therapy's mechanism of action differs from that of RT or cytotoxic chemotherapy. Growth of normal cells is controlled by cell cycle progression genes (oncogenes) and by cell cycle arrest genes (tumor suppressor genes). In cancer, alteration of these control genes in malignant cells favors aggressive cell proliferation. Evidence suggests that ANP therapy affects 204 mutated genes in the malignant genome and functions as a "molecular switch" which "turns on" tumor-suppressor genes and "turns off" oncogenes [24,25]. Hence, the antineoplastic action of ANP therapy in pineoblastoma involves restoration of cell cycle control, induction of programmed cell death, and interference with cancer cell metabolism and nuclear transport.

#### Conclusions

We have presented here the case of a ten-month-old female with a persistent pineoblastoma after maximal surgery, who obtained a CR with ANP therapy, suggesting that ANP therapy may be an effective therapeutic option for children with pineoblastoma. Multiple Phase II clinical studies of ANP therapy in a variety of low-and high-grade brain tumors under the Burzynski Research Institute's (BRI's) IND # 43,742 have now been completed and numerous articles have been published [26-66]. Based on the results of Protocol BT-12, cited above, we propose ongoing clinical studies of ANP therapy for children with pineoblastoma.

## Acknowledgements

The authors express their appreciation to Carolyn Powers for preparation of the manuscript and to Ramiro Rivera, Mohamed Khan, Jennifer Pineda and Adam Golunski for their involvement.

#### References

- Gaillard F, Worsley C, Jones J, et al. (2008) Pineoblastoma. Radiopaedia.org. doi. org/10.53347/rID-1883
- de Jong M, Kors W, de Graaf P, Castelijns J, Kivelä T, et al. (2014) Trilateral Retinoblastoma: A Systematic Review and Meta-Analysis. *Lancet Oncol* 15: 1157-1167.

- Dumrongpisutikul N, Intrapiromkul J, Yousem D (2012) Distinguishing Between Germinomas and Pineal Cell Tumors on MR Imaging. *AJNR Am J Neuroradiol* 33: 550-555.
- Louis DN, Perry A, Reifenberger G, von Deimling A, Figarella-Branger D, et al. (2016) The 2016 World Health Organization Classification of Tumors of the Central Nervous System: a summary. *Acta Neuropathol* 131: 803-820.
- Smirniotopoulos J, Rushing E, Mena H (1992) Pineal Region Masses: Differential Diagnosis. *Radiographics* 12: 577-596.
- Rodjan F, de Graaf P, Moll A, Imhof SM, Verbeke JIML, et al. (2010) Brain Abnormalities on MR Imaging in Patients with Retinoblastoma. *AJNR Am J Neuroradiol* 31: 1385-1389.
- 7. Osborn AG, Hedlund GL, Salzman KL (2016) Osborn's Brain. (2nd edn), Elsevier.
- 8. Gaillard F, Worsley C, Sharma R, et al. (2009) Parinaud syndrome. Radiopaedia.org.
- Gilheeny SW, Saad A, Chi S, Turner C, Ullrich NJ, et al. (2008) Outcome of pediatric pineoblastoma after surgery, radiation, and chemotherapy. J Neurooncol 89: 89-95.
- deRojas T, Bautista F, Flores M, Igual L, Rubio R, et al. (2018) Management and outcome of children and adolescents with non-medulloblastoma CNS embryonal tumors in Spain: room for improvement in standards of care. *L Neurooncol* 137: 205-213.
- Fontana EJ, Garvin J, Feldstein N, Anderson RC (2011) Pediatric considerations for pineal tumor management. *Neurosurg Clinic Nm* 22: 39-402.ix.
- Sin-Chan P, Li BK, Ho B, Fonseca A, et al. (2018) Molecular Classification and Management of Rare Pediatric Embryonal Tumors. *Curr Oncol Rep* 20: 69.
- Shukla G, Alexander GS, Bakas S, Nikam R, Talekar K, et al. (2017) Advanced magnetic resonance imaging in glioblastoma: a review. *Chinese Clin Oncol* 6: 40-51.
- Cloughesy TF, Sorensen AG, Wen PK, Macdonald DR, Reardon DA, et al. (2010) Updated response criteria for high-grade gliomas: Response Assessment in Neuro-Oncology (RANO) working group. *J Clin Oncol* 28: 1963-1972.
- Deng X, Yang Z, Zhang X, Lin D, Xu X, et al. (2018) Prognosis of Pediatric Patients with Pineoblastoma: A SEER Analysis 1990-2013. World Neurosurg 118: e871-e879.
- Parikh KA, Venable GT, Orr BA, Choudhri AF, Boop FA, et al. (2017) Pineoblastoma: the experience at St. Jud Children's research Hospital. *Neurosurg* 81: 120-128.
- Mynarek M, Pizer B, Dufour C, van Vuurden D, Garami M, et al. (2017) Evaluation of age-dependent treatment strategies for children and young adults with pineoblastoma: analysis of pooled European Society of Paediatric Oncology (SIOP-E) and US Head Start data. *Neuro Oncol* 19: 576-585.
- Salvanathan SK, Hammouche S, Smethurst W, Salminen HJ, Jenkinson MD (2012) Outcome and prognostic factors in adult pineoblastomas: analysis of cases from the SEER database. *Acta Neurochir (Wein)* 154: 863-869.
- Tate M, Sughrue ME, Rutkowski MJ, Kane AJ, Aranda D, et al. (2012) The long-tern postsurgical prognosis of patients with pineoblastoma. *Cancer* 118: 173-179.
- Claude L, Faure-Conter C, Frappaz D, Mottolese C, Carrie C (2015) Radiation therapy in pediatric pineal tumors. *Neurochir* 61: 212-215.
- Lui APY, Gudenas B, Lin T, Orr BA, Klimo Jr P, et al. (2020) Risk-adapted therapy and biological heterogenetity in pineoblastoma: integrated clinicopathological analysis from the prospective, multi-center SJMBo3 and SJYCo7 trials. *Acta Neuropathologica* 139: 259-271.
- Burzynski SR (1976) Antineoplastons: Biochemical defense against cancer. *Physiol Chem Phys* 8: 275-279.
- Burzynski SR (1986) Synthetic antineoplastons and analogs: Drugs of the Future 11: 679-688.
- Burzynski SR, Patil S (2014) The effect of Antineoplaston A10 and AS2-1 and metabolites of sodium phenylbutyrate on gene expression in glioblastoma multiforme. *J Cancer Ther* 5: 929-945.
- Burzynski SR, Janicki T, Burzynski G (2015) Comprehensive genomic profiling of recurrent classic glioblastoma in a patient surviving eleven years following antineoplaston therapy. *Cancer Clin Oncol* 4: 41-52.
- Burzynski SR, Conde AB, Peters A, Saling B, Ellithorpe R, et al. (1999) A Retrospective Study of Antineoplastons A10 and AS2-1 in Primary Brain Tumors. *Clin Drug Invest* 18: 1-10.
- Burzynski SR, Weaver RA, Lewy RI, Janicki TJ, Jurida GF, et al. (2004) Phase II study of Antineoplaston A10 and AS2-1 in children with recurrent and progressive multicentric glioma: A preliminary report. *Drugs in R & D* 5: 315-326.

- Burzynski SR, Lewy RI, Weaver R, Janicki T, Jurida G, et al. (2004) Long-term survival and complete response of a patient with recurrent diffuse intrinsic brain stem glioblastoma multiforme. *Integ Cancer Ther* 3: 257-261.
- Burzynski SR, Weaver R, Bestak M, Janicki T, Szymkowski B, et al. (2004) Treatment of primitive neuroectodermal tumors (PNET) with antineoplastons A10 and AS2-1 (ANP): Preliminary results of phase II studies. *Neuro Oncol.* 6: 428.
- Burzynski SR, Weaver RA, Janicki, T, Szymkowski B, Jurida G, et al. (2005) Longterm survival of high-risk pediatric patients with primitive neuroectodermal tumors treated with Antineoplastons A10 and AS2-1. *Integ Cancer Ther* 4: 168-177.
- Burzynski SR, Weaver R, Bestak M, Janicki T, Jurida G, et al. (2004) Phase II studies of antineoplastons A10 and AS2-1 (ANP) in children with atypical teratoid/rhabdoid tumors (AT/RT) of the central nervous system: A preliminary report. *Neuro Oncol* 6: 427.
- 32. Burzynski SR (2006) Targeted Therapy for Brain Tumors. In: Yang AV, editor. Brain Cancer Therapy and Surgical Interventions. Nova Science Publishers, Inc, New York.
- Burzynski SR, Janicki, TJ, Weaver RA, Burzynski B (2006) Targeted therapy with Antineoplastons A10 and AS2-1 of high grade, recurrent, and progressive brainstem glioma. *Integ Cancer Ther* 5: 40-47.
- 34. Burzynski SR (2006) Treatments for astrocytic tumors in children: Current and emerging strategies. *Ped Drugs* 8: 167-168.
- Burzynski SR (2007) Recent clinical trials in diffuse intrinsic brainstem glioma. Cancer Ther 5: 379- 390.
- Burzynski SR, Burzynski GS, Janicki TJ (2014) Recurrent glioblastoma multiforme: A strategy for long-term survival. J Cancer Ther 5: 957-976.
- 37. Burzynski SR, Janicki TJ, Burzynski GS, Marszalek A (2014) A phase II study of antineoplastons A10 and AS2-1 in children with high-grade glioma: Final report (Protocol BT-06) and review of recent trials. J Cancer Ther 5: 565-577.
- Burzynski SR, Janicki TJ, Burzynski GS (2014) A phase II study of antineoplastons A10 and AS2-1 in adult patients with recurrent glioblastoma multiforme: Final report (Protocol BT-21). J Cancer Ther 5: 946-956.
- Burzynski SR, Janicki TJ, Burzynski, GS, Marszalek A, Brookman S (2014) A phase II study of antineoplastons A10 and AS2-1 in children with recurrent, refractory or progressive primary brain tumors: Final report (Protocol BT-22). J Cancer Ther 5: 977-988.
- 40. Burzynski SR, Janicki TJ, Burzynski GS, Brookman S (2014) Preliminary findings on the use of targeted therapy with pazopanib and other agents in combination with sodium phenylbutyrate in the treatment of glioblastoma multiforme. *J Cancer Ther* 5: 1423-1437.
- Burzynski GS, Janicki TJ, Marszalek A (2014) Long-term survival (>20 years) of a child with brainstem glioma treated with antineoplastons A10 and AS2-1: A case report. *Neuro Oncol* 11: 16.
- 42. Burzynski SR, Janicki TJ, Burzynski GS, Marszalek A (2014) The response and survival of children with recurrent diffuse intrinsic pontine glioma based on phase II study of antineoplastons A10 and AS2-1 in patients with brainstem glioma. *Childs Nerv* Syst 30: 2051-2061.
- Burzynski S, Janicki T, Burzynski G, Marszalek A (2015) Long-term survival (>13 years) in a child with recurrent diffuse pontine gliosarcoma: A case report. J Ped Hematol Oncol 36: 433-439.
- 44. Burzynski SR, Janicki T, Burzynski G (2015) A phase II study of Antineoplastons A10 and AS in adult patients with primary brain tumors: Final report (Protocol BT-09). J Cancer Ther 6: 1063-1074.
- Burzynski SR, Burzynski G, Janicki J, Marszalek A (2015) Complete response and Long-term survival (>20 years) of a child with tectal glioma: A case report. *Pediatr Neurosurg* 50: 99-103.
- 46. Burzynski SR, Janicki TJ, Burzynski G (2015) A phase II study of Antineoplastons A10 and AS2-1 injections in adult patients with recurrent anaplastic astrocytoma: Final report (Protocol BT-15). *Cancer Clin Oncol* 442: 13-23.
- Burzynski SR, Janicki TJ, Burzynski GS, Marszalek A (2015) A Phase II Study of Antineoplastons A10 and AS2-1 in adult patients with newly-diagnosed anaplastic astrocytoma: Final report (Protocol BT-08). *Cancer Clin Oncol* 4: 28-38.

- Burzynski SR, Burzynski GS, Marszalek A, Janicki J, Martinez-Canca J (2015) Longterm survival (over 20 years), complete response and normal childhood development in medulloblastoma treated with Antineoplastons A10 and AS2-1. J Neurol Stroke 2: 00054.
- Burzynski SR, Burzynski GS, Marszalek A, Janicki TJ, Martinez-Canca JF (2015) Long-term survival over 21 years and pathologically confirmed complete response in pediatric anaplastic astrocytoma: A case report. J Neurol Stroke 2: 00072.
- Burzynski SR, Burzynski GS, Brookman S (2015) A case of sustained objective response of recurrent/progressive diffuse intrinsic pontine glioma with phenylbutyrate and targeted agents. J Cancer Ther 6: 40-44.
- 51. Burzynski SR, Janicki, T, Burzynski G, Marszalek A (2015) A phase II study of antineoplastons A10 and AS2-1 in patients with brainstem gliomas: The report on nondiffuse intrinsic pontine glioma (Protocol BT-11). J Cancer Ther 6: 334-344.
- Burzynski S, Janicki TJ, Burzynski GS (2016) Primary CNS tumors and leptomeningeal, disseminated, and/or multicentric disease in children treated in phase II studies with antineoplastons A10 and AS2-1. *Cancer Clin Oncol* 5: 38-48.
- Burzynski SR, Janicki TJ, Burzynski GS (2016) A phase II study of antineoplastons A10 and AS2-1 in children with low-grade astrocytomas: Final report (Protocol BT-13). J Cancer Ther 7: 837-850.
- Burzynski SR, Janicki TJ, Burzynski GS, Marszalek A (2017) A phase II study of Antineoplastons A10 and AS2-1 in children with brain tumors: Final report (Protocol BT-10). J Cancer Ther 8: 173-187.
- Burzynski SR, Janicki T, Beenken S (2019) Treatment of recurrent glioblastoma multiforme (rGBM) with Antineoplaston AS2-1 in combination with targeted therapy. *Cancer Clin Oncol* 8: 1-15.
- Burzynski SR, Janicki T, Burzynski GS, Beenken S (2021) Long-term survival (27.7 years) following IV Antineoplaston Therapy (ANP) in a 36-year-old-female with a progressive diffuse intrinsic pontine glioma (DIPG). *Int J Radiol Imaging Technol* 7: 073-078.
- Burzynski, SR, Burzynski, GS, Janicki, T, Beenken S (2021) Long-term survival (23 years) in a 26-year-old male after Antineoplaston therapy for a progressive, diffuse intrinsic pontine glioma: A case report. *Int J Brain Disorder Treat* 6: 038-044.
- 58. Burzynski, SR, Janicki T, Burzynski GS, Beenken S (2021) Resolution of clinical signs, a complete response, and long-term survival (>23 Years) in a 3 and ½ month female with a newly diagnosed diffuse intrinsic pontine glioma treated with antineoplastons. *Biomed Res Clin Prac* 6: 1-6.
- Burzynski, SR, Janicki T, Burzynski GS, Beenken S (2021) Diffuse intrinsic pontine glioma in an 11-year-old female treated with antineoplastons: Complete response and > 25-year survival. *Pediatr Neonatal Med* 1: 1-5.
- 60. Burzynski SR, Janicki T, Burzynski GS, Beenken S (2022) A 25-year-old female with diffuse intrinsic pontine glioma surviving for more than nine years following treatment with antineoplastons. *Int J Clin Oncol Cancer Res* 7: 1-7.
- Burzynski SR, Burzynski GS, Janicki T, Beenken S (2022) Twenty-two-year survival in a 15-year-old female with a recurrent posterior fossa ependymoma treated with antineoplastons. Oncol Clin Res 3: 99-105.
- 62. Burzynski S, Burzynski G, Janicki T, Beenken S (2022) Recurrent and progressive ganglioglioma in an 11-year-old male treated with antineoplastons: Partial response with more than nine years and nine months survival and complete resolution of clinical symptoms/signs. *Biomed Res J* 37: 1-13.
- 63. Burzynski S, Burzynski G, Janicki T, Beenken S (2022) Newly diagnosed Multicentric Pilocytic Astrocytoma: Complete Response and >22 Years Survival in a Six Year and Nine-month-old Female Treated with Antineoplastons. Internat J Clin Oncol and Cancer Res 7: 76-82.
- 64. Burzynski S, Burzynski G, Janicki T, Beenken S (2022) Outcomes in Four Children with Persistent, Recurrent, and Progressive Gangliogliomas Treated in Phase II Studies with Antineoplastons A10 and AS2-1. *Neurol Neurosci* 3: 1-9.
- 65. Burzynski S, Burzynski G, Janicki T, Beenken S (2022) Recurrent/Persistent Glioblastoma: Complete Response and 24 Years Disease-Free-Survival in a 45-Year-Old Female Treated with Antineoplastons. *Cancer Studies Therap* 7: 1-6.
- 66. Burzynski S, Burzynski G, Janicki T, Beenken S (2022) Newly diagnosed Glioblastoma: Partial Response and > 27 Years Overall Survival in a 37-Year-Old Male Treated with Antineoplastons. *Recent Adv Clin Trials* 1: 1-7.

Copyright: ©2023 Burzynski SR. This is an open-access article distributed under the terms of the Creative Commons Attribution License, which permits unrestricted use, distribution, and reproduction in any medium, provided the original author and source are credited.